Male anatomy



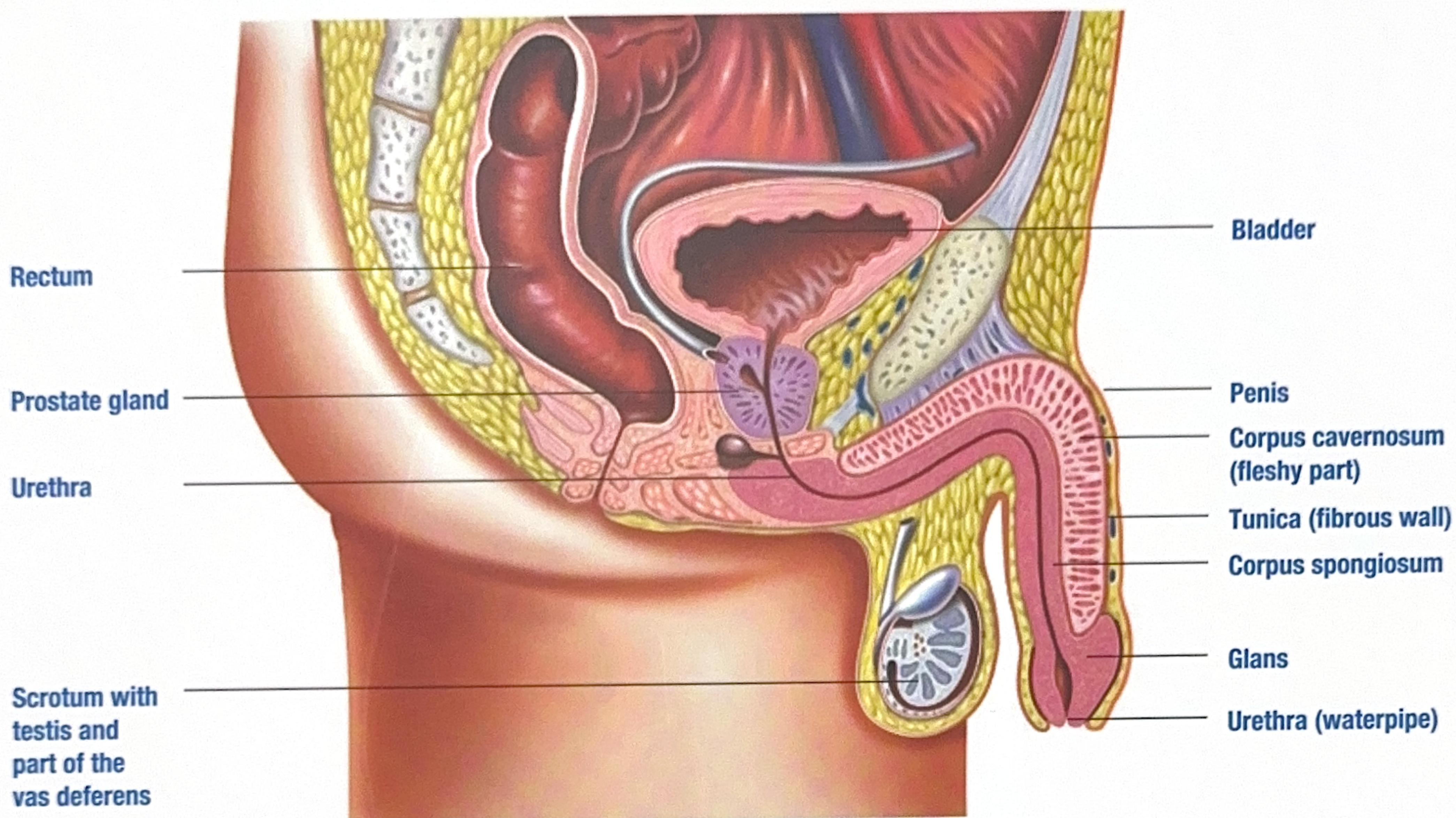

The penis



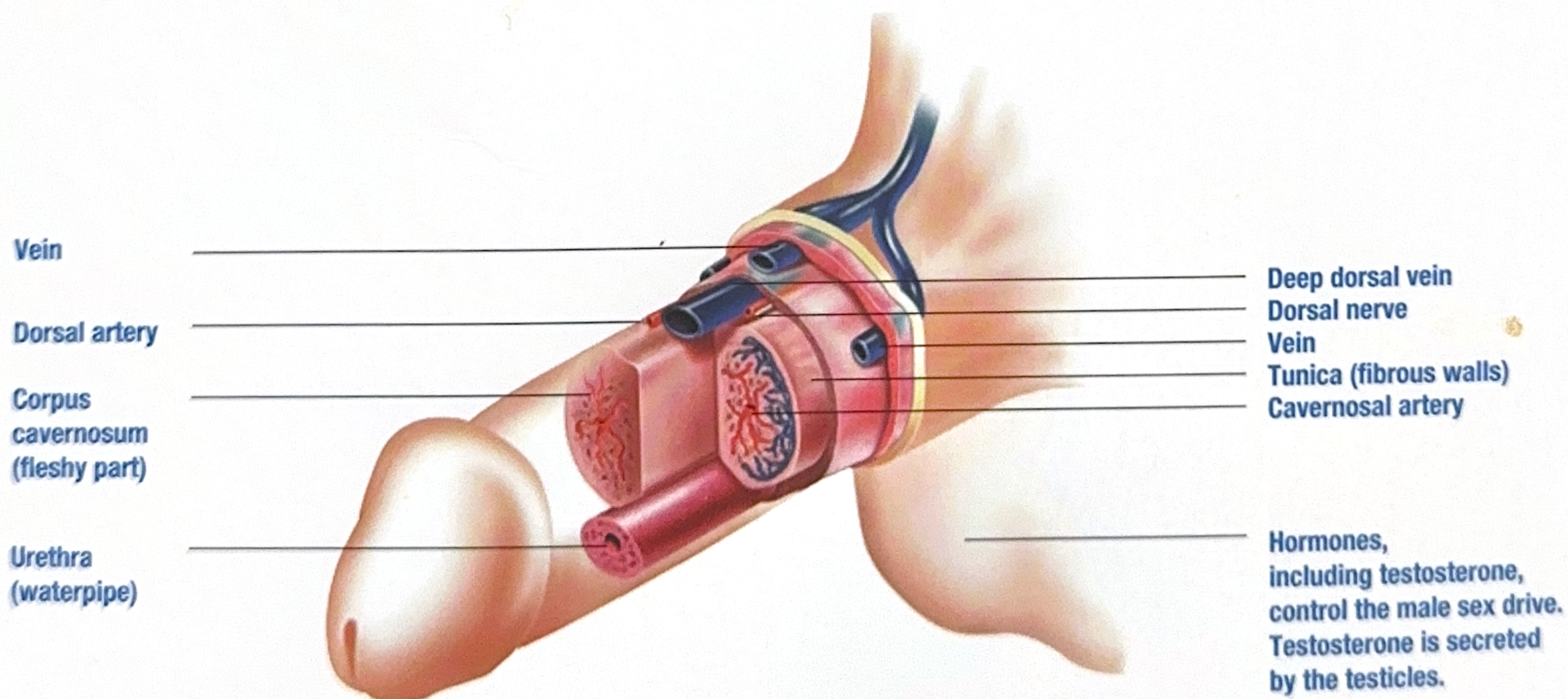

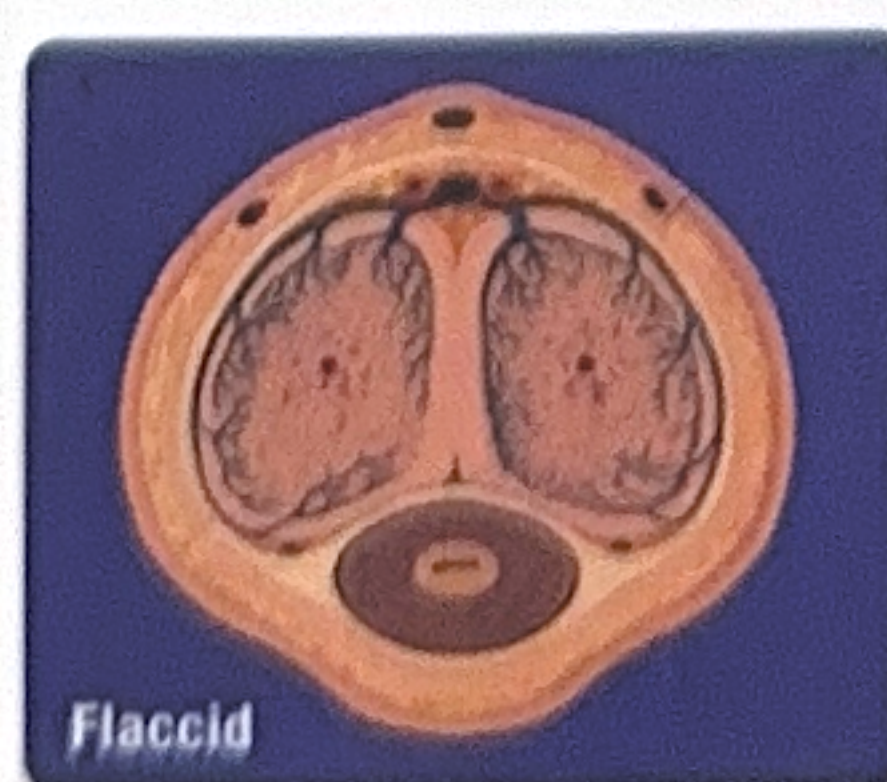

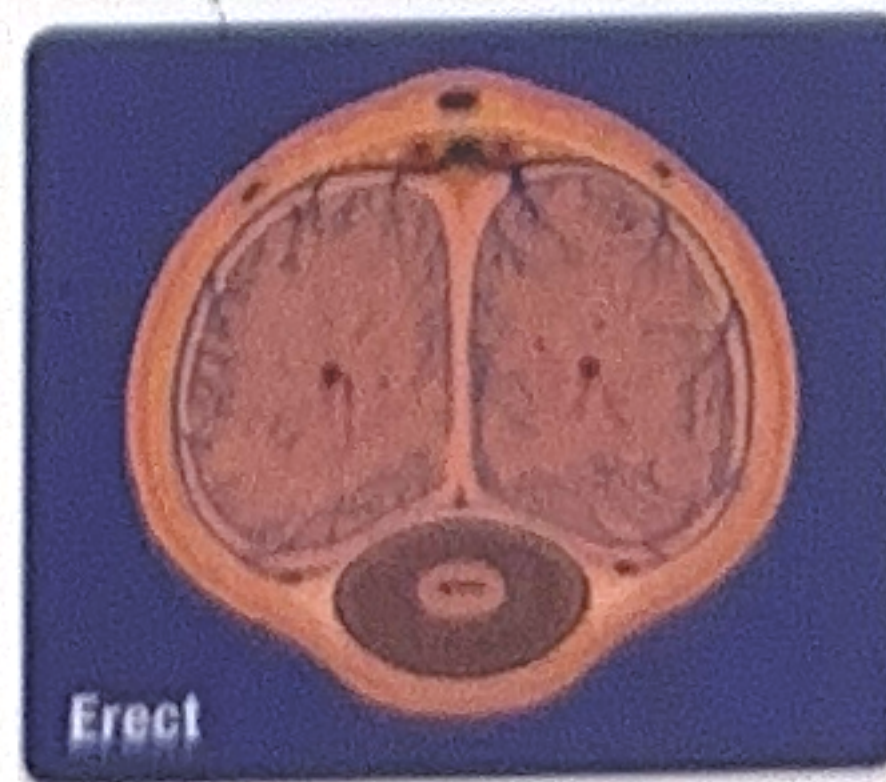

Illustrations adapted from Netter, FH
The Ciba Collection of Medical Illustrations 1965,
The Ciba Pharmaceutical Company.